

4 Medical Terms Skeleton 2

For this video lesson free of charge
please click [here](#)

For further videos and vocabulary
please click on www.Dominique-Clarier.com



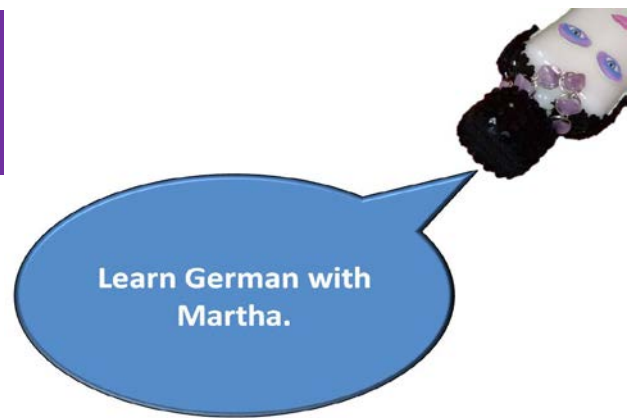

German	English
Das Skelett - 2	Skeleton - 2
der Lendenwirbel (m) die Lendenwirbel (pl)	lumbar vertebra
das Steißbein (nt)	coccyx
die Speiche (f)	radius
das Becken (nt)	pelvis
der Oberschenkelknochen (m)	tighbone; femur
die Kniescheibe (f)	kneecap; patella
das Wadenbein (nt)	fibula
das Schienbein (nt)	shinbone; tibia
der Fußknöchel (m)	ankle; malleolus
der Fußwurzelknochen (m)	tarsal bone
der Mittelfußknochen (m)	metatarsal
der Knochen (m), die Knochen (pl)	bone
das Gelenk (nt), die Gelenke (pl)	joint
die Sehne (f), die Sehnen (pl)	sinew; tendon
das Band (nt), die Bänder (pl)	band; ligament

(m) = Maskulinum (**masculin**), (f) = Femininum (**feminine**), (nt) = Neutrum (**neuter**)

(sing) = Singular (**singular**), (pl) = Plural (**plural**)

(fam) = umgangssprachlich (**informal**)

(hum) = humorvoll (**humorous**), (sl) = Slang (**slang**)

(iron) = ironisch (**ironical**), (pej) = abwertend (**pejorative**)

(Am) = amerikanisches Englisch (**American English**)

(Brit) = britisches Englisch (**British English**)

The content of this document has been compiled with meticulous care and to the best of my knowledge. However, I cannot assume any liability for the up-to-dateness, completeness or accuracy of any of the pages.